CRANIUM



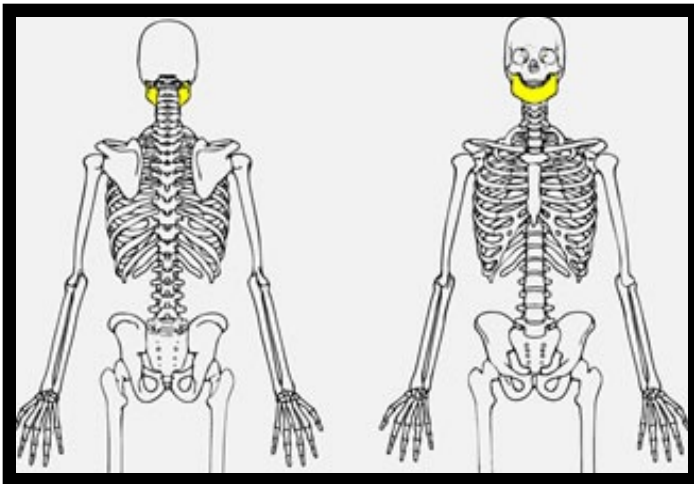

MANDIBLE



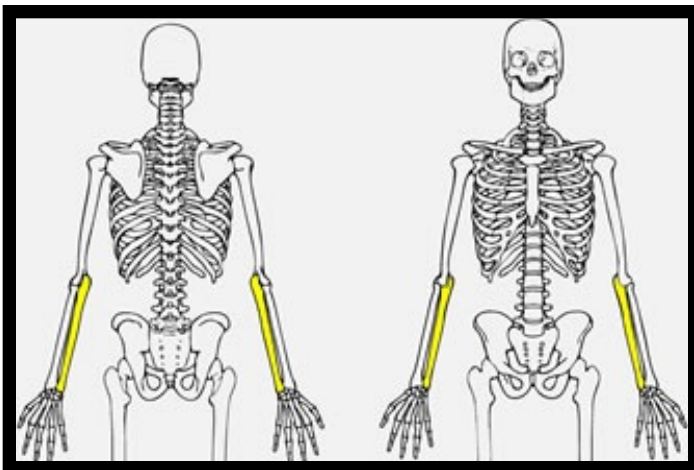

ULNA



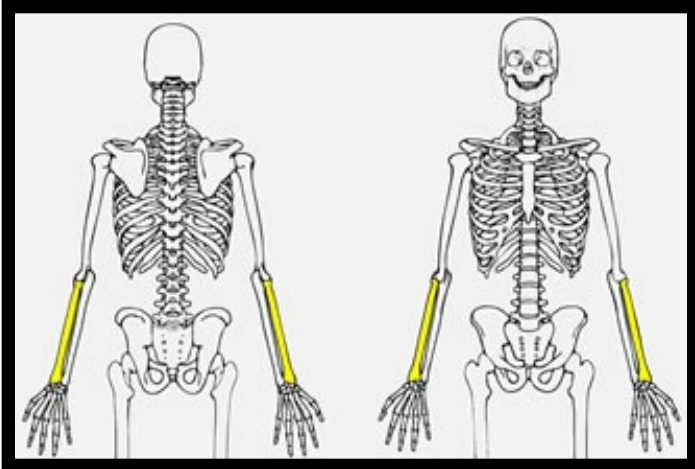

RADIUS



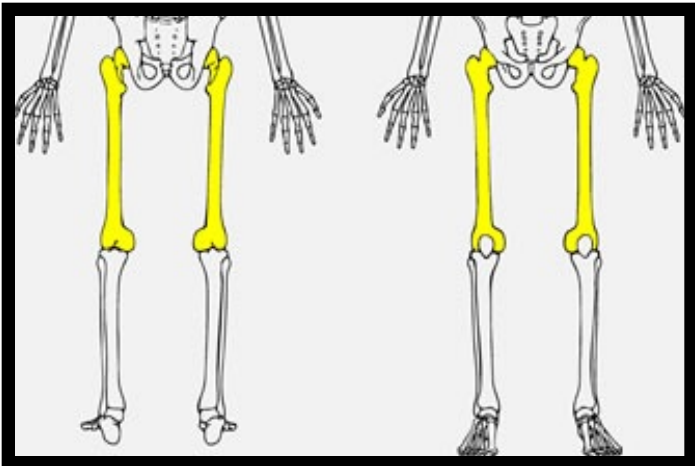

FEMUR



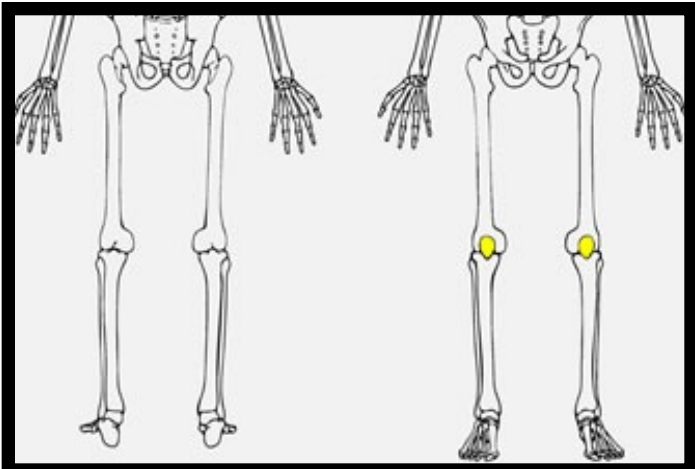

PATELLA



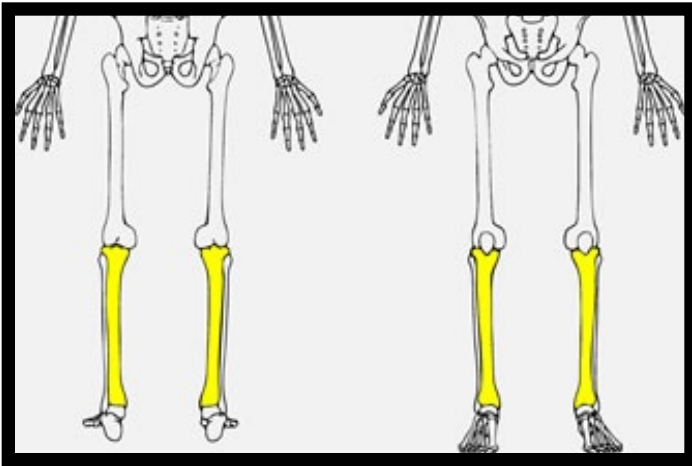

TIBIA



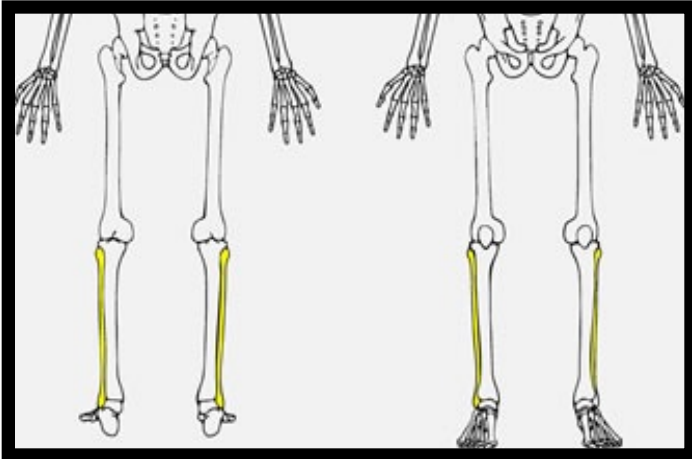

FIBULA



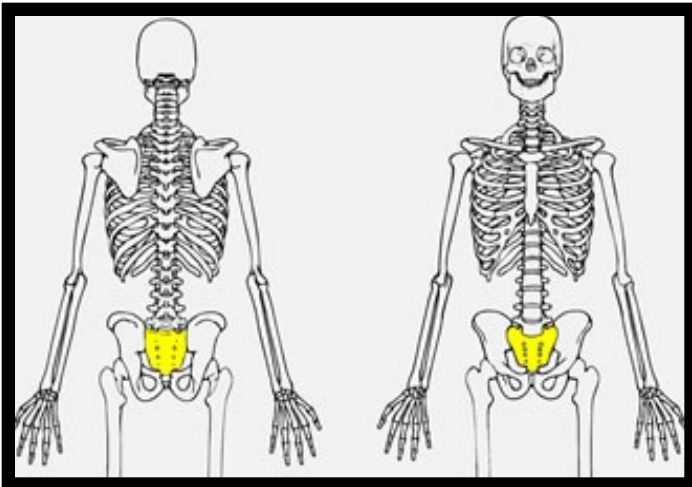

SACRUM



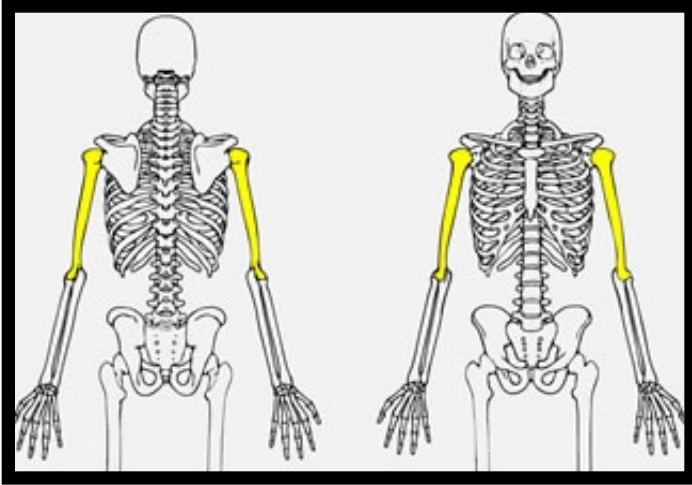

HUMERUS



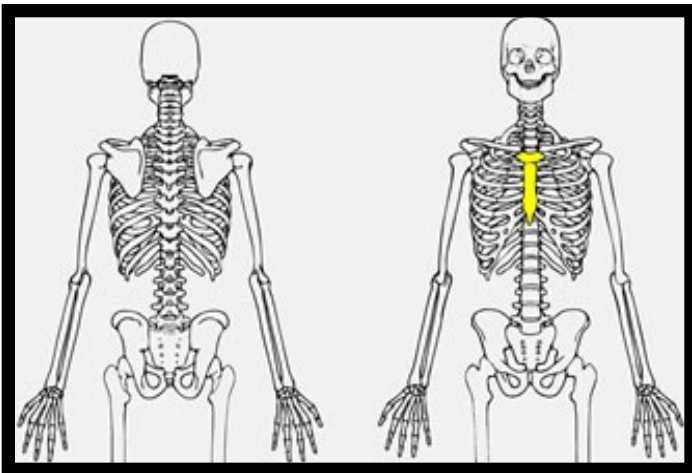

STERNUM



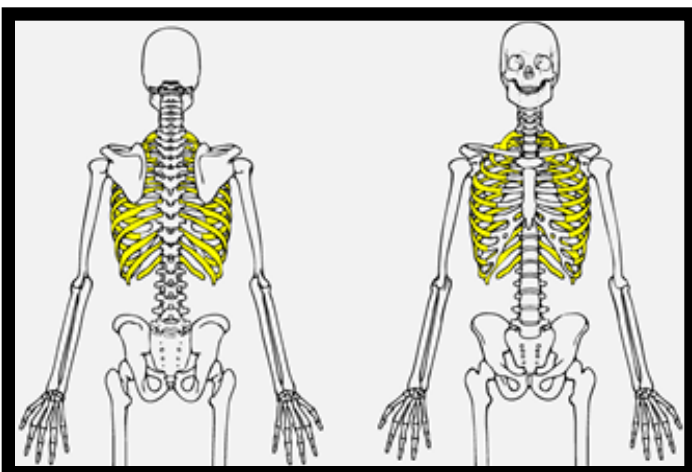

RIBS



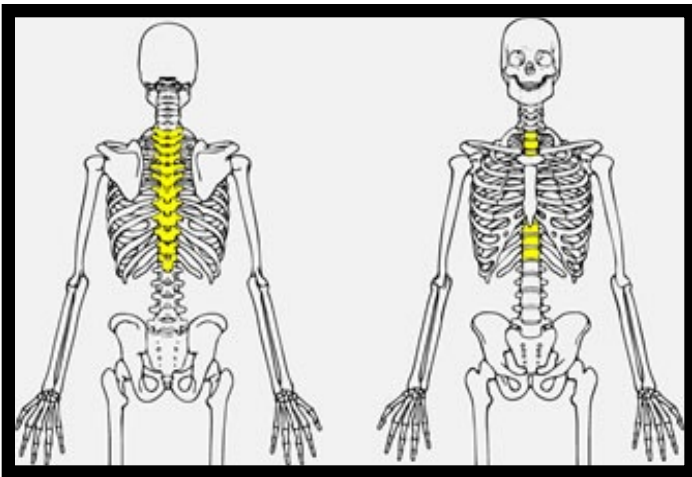

VERTEBRAE



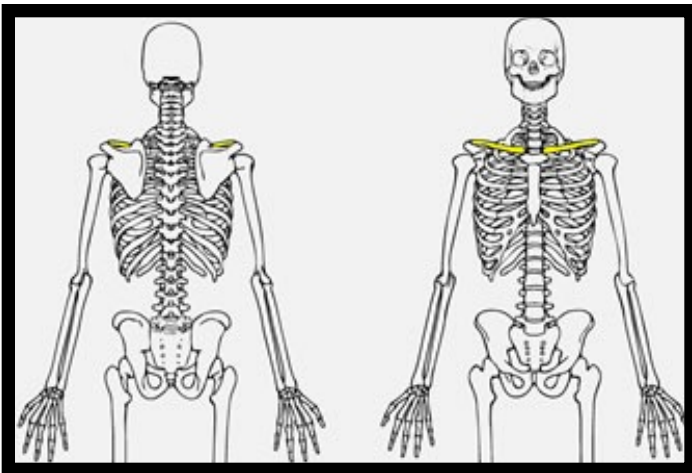

CLAVICLE



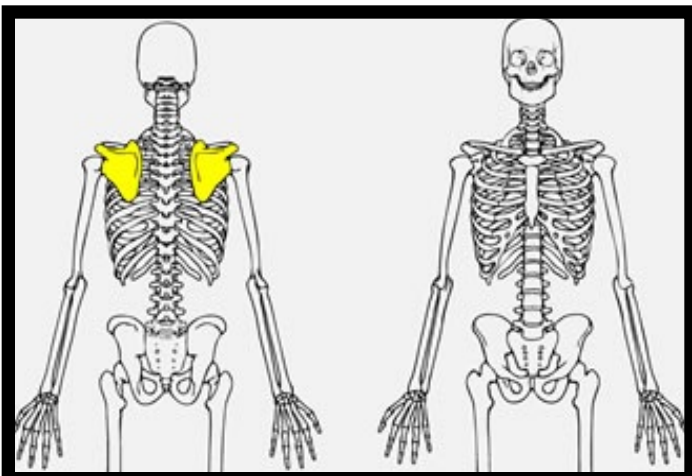

SCAPULA